WESTBRIDGE ONCOLOGY IMAGING

CT / MRI Tumor Assessment Report

Patient ID	SUBJ003
Study ID	KLIN-ONC-DEMO-001
Visit	Week 8
Accession	ONC-003-WEEK_8
Exam date	03-Mar-2026
Report date	04-Mar-2026
Exam	CT chest/abdomen/pelvis with contrast
Indication	Metastatic urothelial carcinoma; protocol tumor assessment per RECIST 1.1
Ordering provider	Investigator, Oncology Site



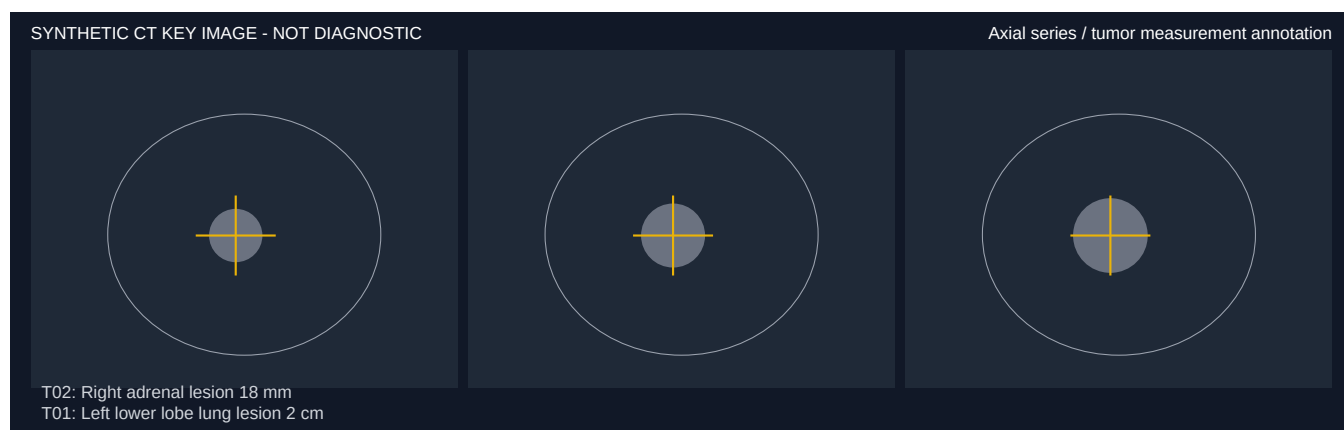

Technique

CT imaging of the chest, abdomen, and pelvis was performed following standard oncology protocol acquisition. Multiplanar reformats were reviewed. Measurements are reported in millimeters.

Comparison

Compared with prior protocol tumor assessment and baseline lesion map.

Findings - Target Lesions

Lesion ID	Anatomic description	Size	Unit	Status
T01	Left lower lobe lung lesion	2	cm	PRESENT
T02	Right adrenal lesion	18	mm	PRESENT

Target lesion sum for this assessment: 20 mm.

Findings - Non-target and New Lesions

Lesion ID	Description	Status	Progression/new lesion comment
NT01	Sclerotic pelvic bone lesion	PRESENT	No

Impression

Protocol follow-up assessment for SUBJ003 at Week 8.

Target lesion sum is 20 mm.

No new measurable lesion is described in this radiology report.

Non-target disease: NT01 present.

Investigator RECIST Worksheet Entry

Field	Entered value
Response criteria	RECIST 1.1

Field	Entered value
Target lesion response	PR
Non-target lesion response	NON-CR/NON-PD
New lesion response	NO NEW LESIONS
Overall response	PR
Accepted by investigator	Yes

Extraction target for demo

Expected extraction: subject_id, visit, assessment_date, method, lesion_id, lesion_category, lesion_description, measurement_value, measurement_unit, lesion_status, non_target_status, new_lesion_present, RECIST response fields. Maps primarily to TU, TR, and RS.